CORRECTION OF OPEN BITE CAUSED BY PACIFIER Dr. Wassim Aoun

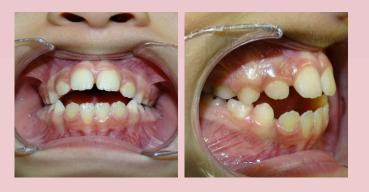



THE PARENTS OF THIS 7-YEAR-10-MONTH-OLD PATIENT, WHO PRESENTS WITH AN ANTERIOR OPEN BITE (PRIMARILY CAUSED BY PROLONGED PACIFIER USE), CONSULTED US FOR ADVICE ON HOW TO TREAT THIS MALOCCLUSION.

WE RECOMMENDED A REMOVABLE APPLIANCE AND SWALLOWING EXERCISES WITH FROGGYMOUTH.

THE PATIENT DISAPPEARED FOR A YEAR, LOST THE APPLIANCE AFTER FOUR MONTHS OF USE, BUT CONTINUED USING THE FROGGYMOUTH, AS IT WAS THE ONLY WAY HER PARENTS ALLOWED HER TO WATCH TV.

HERE ARE THE RESULTS OF THE TONGUE REHABILITATION WITH FROGGYMOUTH AFTER ONE YEAR.

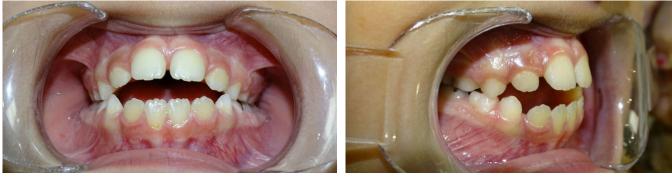

START OF TREATMENT

1 YEAR LATER



